# **CASE REPORT**

# **Open Access**



# Manifestation of leech infestation as severe gastrointestinal bleeding in a 3-year-old boy: a case report and review of the literature

Hamid Reihani<sup>1\*</sup>, Ali Ghanei-Shahmirzadi<sup>1</sup>, Sara Salehi<sup>2</sup>, Narges Ansari-Charsoughi<sup>2</sup>, Fereshteh Karbasian<sup>2</sup> and Mohammad-Hadi Imanieh<sup>3</sup>

# Abstract

**Background:** Leeches are a class of hermaphroditic parasites that can attach to various body parts and start sucking blood. Gastrointestinal (GI) bleeding due to leeches is a rare phenomenon that is more common in less developed countries. Common symptoms include melena, hematemesis, pallor, weakness, and fatigue. Due to the similar symptoms of this issue to the main differential diagnoses of GI bleeding in pediatrics, such as diarrhea, constipation, diverticulitis, esophagitis, and anal fissures, it is challenging to differentiate it from the rest.

**Case presentation:** We present a three-year-old boy who was transferred to our center with hematemesis, tarry stool, and a drop in hemoglobin level. He finally was diagnosed with a leech in his stomach.

**Conclusions:** In less developed counties, the inability to reach safe drinking water, swim in lakes or springs, and inadequate awareness of public health information among individuals can be risk factors for leech infestation.

Keywords: Leeches, Gastrointestinal hemorrhage, Melena, Hematemesis

## Background

When it comes to serving as a physician in developing countries, some extremely rare differential diagnoses should be considered. Leech infestation is one of those rare conditions which can be the source of gastrointestinal (GI) bleeding. Leeches are a group of hermaphroditic parasites that can attach to several areas in the human body and start sucking blood [1]. They surprisingly can engorge up to 890% of their body weight [2]. Furthermore, they have some anticoagulant-like enzymes in their saliva that can lead to severe bleeding after infestation, which in complicated cases can also lead to the patient's death [3, 4]. They can involve various parts of the GI

\*Correspondence: Hmid.reihani@gmail.com

<sup>1</sup> Student Research Committee, School of Medicine, Shiraz University of Medical Sciences, Shiraz, Iran

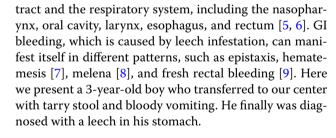

## **Case presentation**

A 3-year-old boy was transferred to our emergency department, which is a referral center, from a primary care hospital near his house. Tarry stool from a week ago and hematemesis that started yesterday were his main complaints. According to the patient's mother, his stool began to darken last week, but they didn't consider it an important issue. Then, 2 days prior to admission, he suddenly vomited blood and was rushed to the nearest local hospital (Fig. 1). At the time, he had a drop in



© The Author(s) 2022. **Open Access** This article is licensed under a Creative Commons Attribution 4.0 International License, which permits use, sharing, adaptation, distribution and reproduction in any medium or format, as long as you give appropriate credit to the original author(s) and the source, provide a link to the Creative Commons licence, and indicate if changes were made. The images or other third party material in this article are included in the article's Creative Commons licence, unless indicated otherwise in a credit line to the material. If material is not included in the article's Creative Commons licence and your intended use is not permitted by statutory regulation or exceeds the permitted use, you will need to obtain permission directly from the copyright holder. To view a copy of this licence, visit http://creativecommons.org/licenses/by/4.0/. The Creative Commons Public Domain Dedication waiver (http://creativecommons.org/publicdomain/zero/1.0/) applies to the data made available in this article, unless otherwise stated in a credit line to the data.

Full list of author information is available at the end of the article

hemoglobin level, which was followed by a blood transfusion, and he also started on ondansetron and pantoprazole. The patient's hemoglobin level was at acceptable levels following transfusion; however, a control complete blood count analysis at 18 hours' post-admission showed a decrease in hemoglobin level. Therefore, after having packed red blood cell transfusion, he was referred to our hospital for further investigation of the underlying disease. The laboratory course of hemoglobin and hematocrit is shown in Fig. 2.

First evaluation of the patient at the emergency department revealed that he had a blood pressure of 110/70 mmHg, a pulse rate of 120 beats per minute, a respiration rate of 18, and an oxygen saturation of 98%. His general appearance was slightly pale, but he did not have any complaints of vomiting or diarrhea. There was no evidence of petechiae, purpura, or bruising on his skin. Oropharynx was without inflammation or lesion, and there was no nasal polyp, obstruction, or abnormal discharge from the nasal mucosa. His parents did not declare any history of trauma or bleeding diathesis. Furthermore, the liver and spleen were not palpable on abdominal examination. The digital rectal examination revealed no anal lesion; however, melena was clearly visible. The patient's medical history revealed that he was diagnosed with Gastroesophageal reflux disease (GERD) at the age of two. He was on omeprazole 10 mg orally once a day, but had stopped taking it 2 months prior to admission.

In our department, the patient's laboratory tests were normal, and his hemoglobin level was 6.33 mmol/L, so there was no need to inject the packed cell again. The patient's coagulation parameters were also in the standard range. However, he was scheduled for an upper endoscopy due to the history of hemoglobin drop during his previous hospitalization. Endoscopy reported the esophagus to be completely intact. Still, the stomach was not entirely visible due to the large volume of fresh blood, and the exact site of the bleeding was not localized (Fig. 3), so re-endoscopy was recommended to find the bleeding cause. The next day, while the patient was

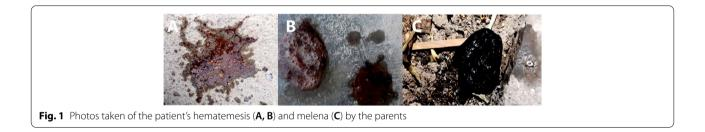

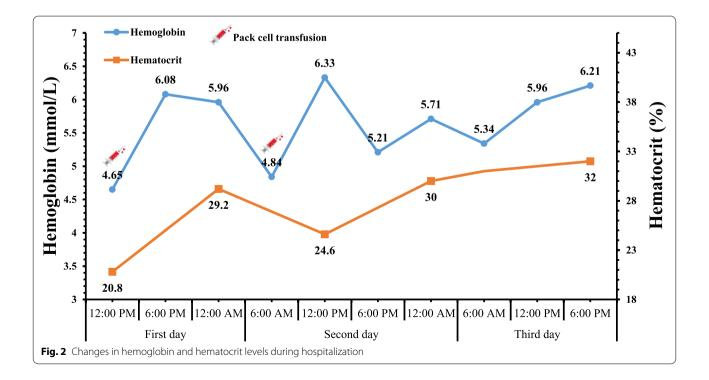

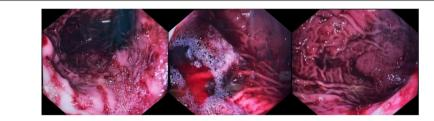

Fig. 3 Stomach was full of fresh blood and was not entirely visible for finding the underlying cause

preparing for re-endoscopy, his mother noticed slight bleeding from her son's mouth, along with his complaint of severe nausea. He then vomited a three-centimeterlong leech, shown in Fig. 4. Afterward, he reported a history of swimming in a spring near his home and drinking water there. Eventually, he was monitored for 24 hours, and his hemoglobin status was stable. Therefore, he was discharged in good general condition with the essential recommendations to his parents.

## **Discussion and conclusions**

Leeches are a large group of hematophagous hermaphroditic ectoparasites with many different species like sand leeches or aquatic leeches [10]. In some developing countries where people may use ponds or sewages water, it's possible to get affected by aquatic leeches. For the most part, leeches' main target is nasopharyngeal area [11]. But in some cases, it was reported to affect the rectum or esophagus [6, 10]. Due to the variety of leech infestation sites, this disease manifests itself with different symptoms such as epistaxis [8], hematemesis [7, 12], melena, rectal bleeding [6], and even cough [7]. For a comprehensive review of this topic, we conducted an advanced search of the PubMed/ Medline, Scopus, and Web of Science databases using keywords and Mesh terms ("leeches" [Mesh], leech, hirudinea, "gastrointestinal Hemorrhage"[Mesh], hematochezia, hematemesis, melena), which are presented in Table 1.

According to the collected studies, the majority of them occurred in children [5–8, 14–17, 19, 20, 22], which can highlight the role of parents in monitoring their children's high-risk behaviors because the child does not understand the difference between healthy and non-drinking water. On the other hand, we surveyed the study countries and found that almost all were in low- or lower-middle-income countries with less access to clean water and less public health information [6, 13, 14, 16, 20, 22]. Finally, the source of this unhealthy water is usually reported springs, natural lakes, and rivers [5, 6, 12, 16, 19, 22], which are primarily located in rural areas and far from cities, and in some reports, just swimming in such waters and not even drinking from them can increase the probabilities of catching leech infestation.

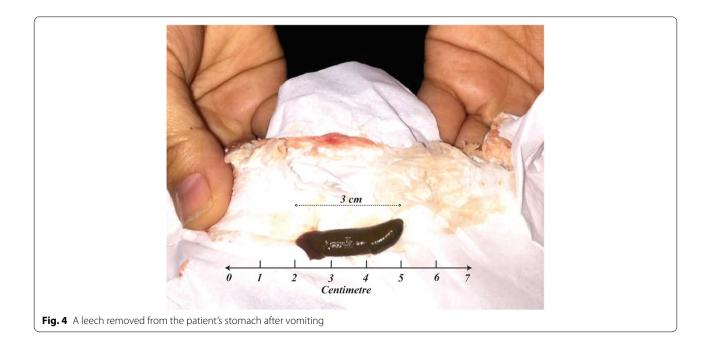

# Table 1 Characteristics of 11 included Case reports

Author, year	Age, gender	Country	Symptoms at presentation	Leech binding- location	Probable source	Hemoglobin (g/dl)	Endoscopy/ Colonoscopy/ Laryngoscopy report
	4, Male	Ethiopia	Rectal bleeding, vomiting	Rectum	Small river near their house	NR	NR
Narayan et al. 2017 [13]	18, Male	India	Rectal bleeding, tenesmus	Rectum	Water logged field	4.96	presence of an ulcer of size 0.5 cm × 1 cm with hooklets and the head of leech attached at 10 cm from anal verge
Mamoudou et al. 2015 [14]	3, Male	Niger	Hematemesis, melena, epigas- tralgia	Behind the glottis	Drinking fresh- water	5.15	endoscopic explora- tion revealed a normal-appearing mucosa
Kani et al. 2014 [12]	72, Male	Turkey	Hematemesis	Hypo-pharyngeal	Drinking water from an open trough	7.26	Several crater-type lesions located in oropharynx, tongue, esophagus, stomach
Koraichi et al. 2014 [8]	3, Female	Morocco	Melena, epistaxis	Nasopharynx	Drinking fresh- water	4.34	Nasopharynx bleed- ing, small red mass in the pharynx.
Abuhandan et al. 2012 [ <mark>15</mark> ]	5, Male	Turkey	Epistaxis, hemate- mesis	Oropharynx	NR	4.59	NR
Rafeey et al. 2012 [16]	9, Male	Iran	Hematemesis, fever	Nasopharynx	Bathed in a pond	7.26	Endoscopy: normal, detected with ENT examination
Al et al. 2011 [9]	33, Male	Turkey	Rectal bleeding, anorectal discom- fort	Rectum	Swimming in a contaminated pool	6.21	Dark brown, smooth foreign body just above the internal hemorrhoid swelling
Taskesen et al. 2009 [7]	1, Male	Turkey	Cough, coryza, epistaxis, hemate- mesis	Nose	Deep well near the family home	2.79	NR
Basu et al. 2004 [17]	4, Female	India	Rectal bleeding	Large bowel	NR	4.34	No active bleeding site was seen
Demirören et al. 2003 [5]	3, Male	Turkey	Exhaustion, pallor, hematemesis, melena	Oropharynx	Pool near the fam- ily home	1.86	NR
Raj et al. 2000 [18]	68, Female	Malaysia	Rectal bleeding, sensation of want- ing to defecate	Rectum	NR	3.97	Fresh blood in the rectum and sigmoid colon
lraqi et al. 1999 [19]	1.5, Male	Morocco	Hematemesis, dyspnea	Laryngopharyn- geal	Bathed in fresh water	4.96	Nothing pathologi- cal in the digestive tract
Estambale et al. 1992 [ <mark>20</mark> ]	3, Male	Kenya	Cough, hematem- esis, epistaxis	Not sure	NR	2.61	NR
el-Awad et al. 1990 [21]	10, Male	Saudi Arabia		Posterior pharyn- geal wall	Bathed in ponds and sometimes drank water from them	Low	Did not show any abnormality
Singh et al. 1979 [22]	3, Male	Kabul	Cough, dyspnea, hematemesis	Not sure	Pond which is heavily infested with leeches	NR	NR

NR not reported

The most exciting aspect of our case is the possibility of leech infestation in our patient's stomach, which was not reported in other studies summarized in Table 1. In our physical examination, the nasopharynx was clear and without any lesions or bleeding; plus, endoscopy did not reveal any lesions in the esophagus and duodenum. Moreover, his mother detected the parasite in his vomiting contents. These clues have led us to believe leech infestation in the stomach is the most probable scenario in our case. Our rationale for this assumption is the long-term usage of proton pump inhibitors (PPIs) by the patient, which led to the modification of the patient's gastric acid production, made him vulnerable to leech implantation in his stomach. Because gastric acid plays an essential role against parasitic diseases such as Diphyllobothrium latum, Giardia lamblia, and Strongyloides stercoralis [23, 24].

In conclusion, leech infestation is one of the rare reasons for GI bleeding, mainly reported in less developed countries where people cannot reach safe drinking water. Therefore, a history of consuming non-potable water or swimming in ponds or springs in cases where parasites are suspected is a must, especially in children, due to their less awareness of the health issues.

#### Abbreviations

GI: Gastrointestinal; GERD: Gastroesophageal reflux disease; NR: Not reported.

#### Acknowledgements

The authors would like to be grateful to the patient and his parents for their participation in the current study.

#### Authors' contributions

MI and FK, and SS designed the study and revised the manuscript. HR, AG, and NA were in charge of collecting data and writing the manuscript. All authors read and approved the final manuscript.

#### Funding

None.

#### Availability of data and materials

Data of the patient can be requested from the authors. Don't hesitate to get in touch with the corresponding author if you are interested in such data.

## Declarations

#### Ethics approval and consent to participate

Our study has been reviewed and approved by the Medical Ethics Committee of Shiraz University of Medical Sciences.

#### **Consent for publication**

Written informed consent was obtained from the patient's parents to publish this Case report and any accompanying images. A copy of the written consent is available for review and can be requested at any time by the journal's editor.

#### **Competing interests**

The authors declare that they have no competing interest.

#### Author details

<sup>1</sup>Student Research Committee, School of Medicine, Shiraz University of Medical Sciences, Shiraz, Iran. <sup>2</sup>Department of Pediatric Gastroenterology, Shiraz University of Medical Sciences, Shiraz, Iran. <sup>3</sup>Gastroenterohepatology Research Center, Shiraz University of Medical Sciences, Shiraz, Iran.

Received: 21 April 2022 Accepted: 26 November 2022 Published online: 08 December 2022

#### References

- Mumcuoglu KY. 60 Other Ectoparasites: Leeches, Myiasis and Sand Fleas. In: Farrar J, Hotez PJ, Junghanss T, Kang G, Lalloo D, White NJ, editors. Manson's Tropical Infectious Diseases (Twenty-third Edition). London: W.B. Saunders; 2014. p. 843–7.e1.
- Al-Hadrani A, Debry C, Faucon F, Fingerhut A. Hoarseness due to leech ingestion. J Laryngol Otol. 2000;114(2):145–6.
- Cundall DB, Whitehead SM, Hechtel F. Severe anaemia and death due to the pharyngeal leech Myxobdella africana. Trans R Soc Trop Med Hyg. 1986;80(6):940–4.
- Joslin J, Biondich A, Walker K, Zanghi N. A comprehensive review of hirudiniasis: from historic uses of leeches to modern treatments of their bites. Wilderness Environ Med. 2017;28(4):355–61.
- Demirören K, Calişkan U. Unexpected result in the etiological approaching to an anemic case: a leech infestation. Pediatr Hematol Oncol. 2003;20(7):547–50.
- Tilahun T, Babu H, Berhane M. Leech in the rectum causing lower Gl bleeding in a four years old child: a case report. Ethiop J Health Sci. 2020;30(6):1055–7.
- Taskesen M, Katar S, Basçik H. An unusual cause of gastrointestinal bleeding and severe anemia in a child: leech infestation. J Trop Pediatr. 2009;55(5):338–9.
- El Koraichi A, Ayoubi A, Benjelloun MY, Bentalha A, El Kettani SE. Melena revealing a nasopharyngeal leech: a paediatric case. Arab J Gastroenterol. 2014;15(1):36–7.
- Al B, Yenen ME, Aldemir M. Rectal bleeding due to leech bite: a case report. Ulus Travma Acil Cerrahi Derg. 2011;17(1):83–6.
- 10. GB W. Leeches and leech infestation. Mansons Trop Dis. 1998;20:1523–5.
- 11. Bergua A, Vizmanos F, Monzon F, Blasco R. Unavoidable epistaxis in the nasal infestation of leeches. Acta Otorrinolaringol Esp. 1993;44(5):391–3.
- 12. Kani HT, Aydin Y, Yalcin N, Kaymakci M, Akin H. Hypopharyngeal hirudiniasis presenting as hematemesis. Endoscopy. 2014;46(Suppl 1):UCTN:E550.
- Narayan J, Nath P, Singh A, Padhi PK, Parida PK, Pati GK, et al. Leech infestation presenting as severe rectal bleeding. J Digest Endosc. 2017;8(3):132–3.
- 14. Mamoudou D, Diarra M, Ahidan R, Garba M, Idrissi M, Hida M. Upper gastrointestinal bleeding revealing a leech. Pan Afr Med J. 2015;22:155.
- Abuhandan V, Calik M, Demir N, Aycicek A. A Case of Hirudiniasis with Upper Gastrointestinal Bleeding. J Emerg Med Case Rep. 2012;3:91–2.
- Rafeey M, Jabbari-Mogaddam Y. Intermittent gastrointestinal bleeding in a child: leech infestation. Iran J Pediatr. 2012;22(4):572–3.
- 17. Basu S, Chandra PK, Basu S. A leech in the large bowel. J R Soc Med. 2004;97(2):83.
- Raj SM, Radzi M, Tee MH. Severe rectal bleeding due to leech bite. Am J Gastroenterol. 2000;95(6):1607.
- 19. Iraqi MR, Squali FZ. Hematemesis and respiratory airway obstruction due to leeches. Arch Pediatr. 1999;6(4):479–80.
- 20. Estambale BB, Knight R, Chunge R. Haematemesis and severe anaemia due to a pharyngeal leech (Myxobdella africana) in a Kenyan child: a case report. Trans R Soc Trop Med Hyg. 1992;86(4):458.
- el-Awad ME, Patil K. Haematemesis due to leech infestation. Ann Trop Paediatr. 1990;10(1):61–2.
- 22 Singh M, Naim AF. Respiratory obstruction and haematemesis due to leech. Lancet. 1979;2(8156-8157):1374.
- Giannella RA, Broitman SA, Zamcheck N. Influence of gastric acidity on bacterial and parasitic enteric infections. Ann Intern Med. 1973;78(2):271–6.
- 24. Fisher L, Fisher A. Acid-suppressive therapy and risk of infections: pros and cons. Clin Drug Investig. 2017;37(7):587–624.

## **Publisher's Note**

Springer Nature remains neutral with regard to jurisdictional claims in published maps and institutional affiliations.