CASE REPORT





Early molecular diagnosis of BRAF status drives the neurosurgical management in BRAF V600E-mutant pediatric low-grade gliomas: a case report

Gianluca Piccolo^{1,2}, Antonio Verrico², Giovanni Morana³, Gianluca Piatelli⁴, Patrizia De Marco⁵, Valentina Iurilli⁶, Manila Antonelli⁷, Gabriele Gaggero⁸, Antonia Ramaglia⁹, Marco Crocco^{1,2}, Samuele Caruggi¹, Claudia Milanaccio², Maria Luisa Garrè² and Marco Pavanello^{4*}

Abstract

Background: To date, this is the only report showing with close and consecutive magnetic resonance images the extremely rapid response of two types of pediatric low-grade gliomas (PLGG) to vemurafenib and its impact on the surgical approach.

Cases presentation: We report two cases of symptomatic PLGG treated with vemurafenib, a BRAF inhibitor: in a 12-year-old girl it was used as first-line medical treatment, reducing the tumor by 45% within a month and stabilizing to 76% after a year; in a 3-year-old boy with no improvement after SIOP LGG 2004 Protocol, vemurafenib induced in only one week a 34% shrinkage and solved the hydrocephalus, avoiding surgical operation.

Discussion and conclusions: Our cases demonstrate how an early molecular diagnosis of BRAF mutations through the neurosurgical biopsy is essential to promptly start targeted therapies., whose effect can influence both therapeutic and surgical decisions, hopefully reducing the occurrence of second neurosurgery with associated risks of neurological sequelae.

Keywords: Case report, Vemurafenib, Neurosurgery, Brain tumors, BRAF

Background

Pediatric low-grade gliomas (PLGG) are the most frequent brain tumors in children [1]. The most common genetic aberrations in PLGG result in constitutive activation of a proto-oncogene of the mitogen-activated protein kinase pathway BRAF (B-Raf, a serine/threonineprotein kinase) [2–5], encoding for a protein involved in cell signaling and growth. In particular, the missense

*Correspondence: pavanellomarco.mp@gmail.com

⁴ Neurosurgery Department, IRCCS Istituto Giannina Gaslini, Via G. Gaslini 5, 16147 Genoa, Italy

Full list of author information is available at the end of the article



BRAF V600E is an oncogenic driver mutation that results in a loss of inhibition and gives BRAF oncogenic potential. PLGGs with this variant show a good response to targeted approaches such asvemurafenib (PLX4032), an orally available selective BRAF inhibitor [6]. Vemurafenib as single agent has proved to determine both radiological and clinical response in pediatric gangliogliomas [7–9], optic pathway gliomas [10], desmoplastic infantile astrocytoma [5], and high-grade gliomas [11, 12].

Here we describe the extremely rapid radiological response to vemurafenib shown by two *BRAF*-positive mutant PLGGs and the consequent effect on surgical decisions.

© The Author(s) 2022. **Open Access** This article is licensed under a Creative Commons Attribution 4.0 International License, which permits use, sharing, adaptation, distribution and reproduction in any medium or format, as long as you give appropriate credit to the original author(s) and the source, provide a link to the Creative Commons licence, and indicate if changes were made. The images or other third party material in this article are included in the article's Creative Commons licence, unless indicated otherwise in a credit line to the material. If material is not included in the article's Creative Commons licence and your intended use is not permitted by statutory regulation or exceeds the permitted use, you will need to obtain permission directly from the copyright holder. To view a copy of this licence, visit http://creativecommons.org/ficenses/by/4.0/. The Creative Commons Public Domain Dedication waiver (http://creativecommons.org/publicdomain/zero/1.0/) applies to the data made available in this article, unless otherwise stated in a credit line to the data.

Cases presentation

A 12-year-old girl presented with progressive motor impairments, right-sided hemiparesis, and homonymous right hemianopsia. Brain MRI at admission demonstrated an extensive intra-axial lesion involving the left basal ganglia, hypothalamus, and diencephalicmesencephalic junction, with exophytic components extending into the pre-pontine cistern and to the left temporal-mesial region. The mass effect caused a noncompensated hydrocephalus, urgently treated with a ventriculoperitoneal shunt. A subtotal resection was then performed, leading to the histological diagnosis of Ganglioglioma. The option of a second surgery with the objective of a extended debulking was also considered, but when Sanger sequencing of tumor tissue identified the *BRAF V600E* variant, a targeted medical approach was preferred. After specific consent was obtained from our Institution and the family, vemurafenib was started adopting a dose escalating protocol, with initial dose of 480 mg/m² daily, progressively increased up to 1080 mg/m² strictly monitoring cutaneous and cardiological adverse effects. In two weeks motor skills clearly improved. A brain MRI performed one month after treatment showed a 45% shrinkage of the mass according to RANO criteria. It raised up to 70% in 5 months and stabilized to 76% after one year (Fig. 1). Clinically, the patient

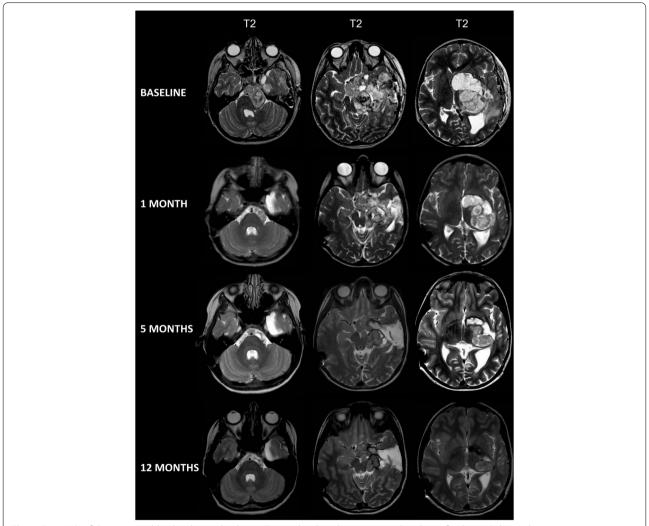

Fig. 1 Brain MRI of the 12-year-old girl with ganglioglioma. T2-weighted axial sequences at baseline (after biopsy) show a heterogeneous mass with epicenter in the hypothalamic-chiasmatic region, prominent involvement of the left basal ganglia and thalamus, and caudal exophytic extension with midbrain compression. Follow-up MRI at 1 month from starting vemurafenib shows quick and evident shrinkage (-45%, according to RANO criteria) with prominent regression of the left prepontine component. Mass reduction continues at 5 months (-70%) and is stable at 12 months (-76%)

achieved better balance control, an almost complete resolution of the right arm paresis, and gait improvement. Several adverse effects occurred during the therapy, mainly involving the skin (photosensitivity with diffuse maculo-papular rash – grade 3, according to the Common Terminology Criteria for Adverse Events 4.0 – and grade 2 alopecia) but also grade 1 hypercholesterolemia, neutropenia, and QT prolongation were reported. In order to reduce these effects, after 21 months the therapy was changed to the combination of dabrafenib and trametinib, currently ongoing.

The second case is the one of a 3-year-old boy who presented with blurred vision, bilateral nystagmus, hemiplegic gait, and motor dysfunction of the right extremities. Brain MRI showed an optic pathway/hypothalamic lesion extending along the left optic tract to the basal ganglia. A biopsy of the lesion and ventriculoperitoneal shunting were performed. A Pilocytic Astrocytoma was diagnosed and a first-line treatment according to SIOP LGG 2004 Protocol started. At the end of the induction phase, the tumor had increased and ascites, hydrocephalus, and worse visual impairment occurred. Molecular testing showing BRAF V600E mutation on the initial tumor biopsy was obtained; therefore, the surgical option was postponed and therapy with vemurafenib started (750 mg/m² daily, progressively increased to 1100 mg/ m²). After only 3 days, eyesight improved and a better muscle tone was found. An MRI performed 1 week later showed a 34% volume reduction; ascites decreased too. Brain MRI at two and six months of treatment proved a further shrinkage of 57% and 65% to baseline (Fig. 2). The child quickly and fully recovered, regaining upper limb motor functions, good coordination, improving vision in his left eye and walking abilities. No adverse effects were reported, except for grade 1 hypercholesterolemia and the patient has continued vemurafenib for over 36 months to date. Both patients did not experience any endocrinological dysfunction after starting treatment.

Discussion and conclusions

First-line treatment for PLGG consists of surgery in 80% of all cases. Non-surgical treatment (chemotherapy, radiotherapy) is preferred when the lesion is unresectable, gross total resection cannot be achieved, in case of secondary lesions at radiological follow-up, hemorrhagic cysts, or if threatening neurological symptoms occur [13]. The choice of primary non-surgical treatment is mainly subordinate to the age of the patient, tumor size, and location [14]. Standard first-line chemotherapy for PLGG achieves a tumor reduction in 40-50% of patients and a 5-year Progression-Free Survival (PFS) of 46% [15]. Radiotherapy produces a higher PFS with the cost of worse side effects: this justifies the preference for chemotherapy in younger children [16]. Chemotherapy administration aims at delaying or obviating radiotherapy, thus minimizing its cognitive, endocrine, and vascular consequences [14]. Notably, BRAF V600E PLGG is less responsive to

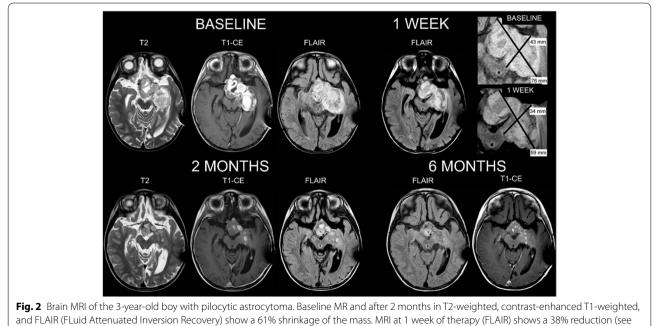

small frames, main diameters are reported in millimeters)

standard first-line chemotherapy and radiotherapy [15, 16].

We describe the rapidity of both clinical and radiological improvement in two patients affected by *BRAF V600E* PLGG once treated with vemurafenib, highlighting how it favorably influenced the subsequent therapeutic and surgical decisions. We aimed to avoid further surgery, in order to reduce the risk of secondary neurological sequelae, as well as limit radiotherapy because of its wellknown late effects. Importantly, in both cases a radical surgical approach would have been hard to perform due to the anatomical localization of the masses and the high risk of permanent impairment.

In the girl, vemurafenib was used as medical frontline therapy, obtaining a sudden reduction in mass dimension and neurological amelioration in only one month. The younger boy was first treated with conventional chemotherapy for PLGG, but after an initial response, disease progression occurred causing a misfunction of the ventriculoperitoneal shunt, hydrocephalus, and ascites. Also in this case, vemurafenib induced a very rapid clinical, neurological and visual improvement, corresponding to radiological reduction detected by MRI after only six days of treatment, thus avoiding a surgical revision of the shunt. The compliance to therapy was very strict in both patients. Notably, we started with lower doses and adopted an escalating approach, with the aim of testing its tolerability and the reducing occurrence of side effects. Importantly, both the patients presented quick shrinkage already in the first days of therapy, before reaching the full dose of medication, thus raising interest as future field of research in finding its lower effective dose.

Typically, in PLGG the incidence of *BRAF V600E* is age-dependent, with a predilection for infants and young children (<3 years of age), tumors have a higher tendency for multicentricity and in some case reports a certain propensity toward a more aggressive behaviour is described [17–20]. Ho et al. demonstrated that *BRAF V600E* -mutant diencephalic PLGGs have a more aggressive clinical course, especially in children under the age of 13 years (5 years PFS 9% *versus* 46% in *BRAF* wildtype) [21].

Several authors have shown the benefits of BRAF inhibition in controlling and reducing LGG progression after first-line treatment [1, 3, 12–14, 21, 22], but only in a few patients it has been used as the first choice at diagnosis instead of standard therapies. In particular, Del Bufalo et al. assessed approximately 60% response to vemurafenib as first-line therapy in a small cohort of 6 patients, with low to mild toxicity [22].

A Phase I Study including 19 patients reported fewer adverse effects in children than in adult patients, for equivalent doses. Of note, only one progressed on therapy, while 4 of the 14 that came off drug progressed in the following year (three within four months) [23]. Unfortunately, vemurafenib did not show the same efficacy in high-grade gliomas, with considerable variability related to the histologic subtype [24].

Van Tilburg et al. reported on how BRAF inhibitors can induce tumor mass shrinkage even when used twice in the same subject: the first administration of vemurafenib for desmoplastic infantile astrocytoma needed three months to determine clinical improvement and volume reduction; treatment was discontinued for a year, then restarted after evidence of disease progression. The second cycle took only three weeks to produce a clinical and radiological response [5].

In a recent study on 56 PLGG from multiple countries, objective responses were observed in 80%, after discontinuation 76.5% experienced rapid progression (median 2,3 months), but upon rechallenge with vemurafenib (\pm a MEK-inhibitor), 90% achieved an objective response [11].

Other authors have already reported on clinical responses to vemurafenib, but no one assessed an imaging improvement earlier than two months after the start of the therapy [10, 25].

In conclusion, we report the abrupt radiological response (correlated to neurological improvement), after only 6 days and four weeks of treatment with vemurafenib; the MRI follow-up showed further shrinkage and then stabilization in mass volume. To our knowledge, this is the first report assessing with consecutive MR images such a quick shrinkage in PLGGs treated with vemurafenib, highlighting the importance of an early investigation of BRAF status in all cases of LGG in children. We also wish to underline the pivotal role of neurosurgical biopsy for molecular diagnosis, in order to let a prompt BRAF mutations identification and guide subsequent targeted therapies. Being our first objective the rapid relief of symptoms due to tumor compression, such a remarkable result adds an important experience on the sparing of surgery-related procedures. The main limitations of this report are the ones expectedly pertaining to a case description involving a single or few patients, being PLGG a quite rare condition and vemurafenib having been adopted as a possible therapeutic strategy in pediatric tumors for a relatively short period. However, our cases demonstrate how a prompt radiological response to vemurafenib, and the related clinical improvement, can influence both therapeutic and surgical decisions, hopefully reducing the occurrence of second neurosurgery with associated risks of neurological sequelae.

Abbreviations

PLGG: Pediatric Low-Grade Gliomas; MRI: Magnetic Resonance Imaging; PFS: Progression-Free Survival.

Acknowledgements

This work was partially supported by the Italian Ministry of Health ("Ricerca Corrente") and by the Associazione per la ricerca sui tumori cerebrali del bambino (ARTUCEBA onlus).

Authors' contributions

G.P.1 and S.C.: study design and data acquisition, analysis and interpretation of data, writing of the manuscript. A.V., G.P.2, M.A, M.C. and C.M.: data collection, contribution to the manuscript, interpretation of the data. GG performed the histological examination. G.M. and A.R. performed brain MRIs and analysed imaging at follow-up. P.D.M performed molecular analysis on the tumour samples. V.I. was responsible for drug approvation and supply. M.L.G.: critical revision of the manuscript. M.P.: study design and supervision. All authors read and approved the final manuscript.

Funding

No funding to declare.

Availability of data and materials

Data sharing not applicable to this article as no datasets were generated or analysed during the current study.

Declarations

Ethics approval and consent to participate

The administration of the drug was approved by the local hospital committee (Comitato Buon Uso del Farmaco – CBUF – Ist. Gaslini) and a written consent obtained by patients' parents.

Consent for publication

Written informed consent to treatment and scientific use of the data has been obtained by the parents of the patients.

Competing interests

The authors declare that they have no competing interests.

Author details

¹Department of Neurosciences, Rehabilitation, Ophthalmology, Genetics, Maternal and Child Health, Università Degli Studi Di Genova, Genoa, Italy. ²Neuro-Oncology Unit, IRCCS Istituto Giannina Gaslini, Genoa, Italy. ³Department of Neuroscience "Rita Levi Montalcini", University of Turin, Via Cherasco 15, 10126 Turin, Italy. ⁴Neurosurgery Department, IRCCS Istituto Giannina Gaslini, Via G. Gaslini 5, 16147 Genoa, Italy. ⁵UOC Medical Genetics, IRCCS Istituto Giannina Gaslini, Genoa, Italy. ⁶Pharmacy Unit, IRCCS Istituto Giannina Gaslini, Genoa, Italy. ⁷Department of Radiological, Oncological and Anatomo-Pathological Sciences, University Sapienza, Viale Regina Elena 324, 00161 Rome, Italy. ⁸Pathology Unit, IRCCS Istituto Giannina Gaslini, Genoa, Italy. ⁹Neuroradiology Unit, IRCCS Istituto Giannina Gaslini, Genoa, Italy. ⁹Neuroradiology Unit, IRCCS Istituto Giannina Gaslini, Genoa, Italy.

Received: 16 May 2022 Accepted: 25 October 2022 Published online: 29 November 2022

References

- Dougherty MJ, Santi M, Brose MS, Ma C, Resnick AC, Sievert AJ, et al. Activating mutations in BRAF characterize a spectrum of pediatric low-grade gliomas. Neuro Oncol. 2010;12:621–30.
- 2. Behling F, Schittenhelm J. Oncogenic BRAF alterations and their role in brain tumors. Cancers. 2019;11:794.
- Horbinski C, Nikiforova MN, Hagenkord JM, Hamilton RL, Pollack IF. Interplay among BRAF, p16, p53, and MIB1 in pediatric low-grade gliomas. Neuro Oncol. 2012;14:777–89.
- Schindler G, Capper D, Meyer J, Janzarik W, Omran H, Herold-Mende C, et al. Analysis of BRAF V600E mutation in 1,320 nervous system tumors reveals high mutation frequencies in pleomorphic xanthoastrocytoma,

ganglioglioma and extra-cerebellar pilocytic astrocytoma. Acta Neuropathol. 2011;121(3):397–405.

- van Tilburg CM, Selt F, Sahm F, Bächli H, Pfister SM, Witt O, et al. Response in a child with a BRAF V600E mutated desmoplastic infantile astrocytoma upon retreatment with vemurafenib. Pediatr Blood Cancer. 2018;65:e26893.
- Bollag G, Hirth P, Tsai J, Zhang J, Ibrahim PN, Cho H, et al. Clinical efficacy of a RAF inhibitor needs broad target blockade in BRAF-mutant melanoma. Nat. 2010;467(7315):596–9.
- Aguilera D, Janss A, Mazewski C, Castellino RC, Schniederjan M, Hayes L, et al. Successful retreatment of a child with a refractory brainstem ganglioglioma with vemurafenib. Pediatr Blood Cancer. 2016;63:541–3.
- del Bufalo F, Carai A, Fig-Talamanca LS, Pettorini B, Mallucci C, Giangaspero F, et al. Response of recurrent BRAFV600E mutated ganglioglioma to Vemurafenib as single agent. J Transl Med. 2014;12:1–7.
- 9. Rush S, Foreman N, Liu A. Brainstem ganglioglioma successfully treated with vemurafenib. J Clin Oncol. 2013;31:159–60.
- 10 Upadhyaya SA, Robinson GW, Harreld JH, Klimo PD, Hoehn ME, Orr BA, et al. Marked functional recovery and imaging response of refractory optic pathway glioma to BRAFV600E inhibitor therapy: a report of two cases. Child's Nerv Syst. 2018;34(4):605–10.
- Nobre L, Zapotocky M, Ramaswamy V, Ryall S, Bennett J, Alderete D, et al. Outcomes of BRAF V600E Pediatric gliomas treated with targeted BRAF inhibition. JCO Precis Oncol. 2020;4:561–71.
- Bautista F, Paci A, Minard-Colin V, Dufour C, Grill J, Lacroix L, et al. Vemurafenib in pediatric patients with BRAFV600E mutated high-grade gliomas. Pediatr Blood Cancer. 2014;61:1101–3.
- Walker DA, Liu J, Kieran M, Jabado N, Picton S, Packer R, et al. A multidisciplinary consensus statement concerning surgical approaches to lowgrade, high-grade astrocytomas and diffuse intrinsic pontine gliomas in childhood (CPN Paris 2011) using the Delphi method. Neuro Oncol. 2013;15:462–8.
- Gnekow AK, Kandels D, Van TC, Azizi AA, Opocher E, Stokland T, et al. SIOP-E-BTG and GPOH Guidelines for diagnosis and treatment of children and adolescents with low grade glioma. Klin Padiatr. 2019;231:107–35.
- 15. Gnekow AK, Walker DA, Kandels D, Picton S, Perilongo G, Grill J, et al. Gnekow AK, Walker DA, Kandels D, Picton S, Giorgio Perilongo, Grill J, et al. Corrigendum to "A European randomised controlled trial of the addition of etoposide to standard vincristine and carboplatin induction as part of an 18-month treatment programme for childhood (≤16 years) low grade glioma – A final report" (Eur J of Canc (2017) (206–225) (S0959804917309218). Eur J Cancer. 2018;90:156–7. https://doi.org/10. 1016/j.ejca.2017.04.019.
- Cherlow JM, Shaw DWW, Margraf LR, Bowers DC, Huang J, Fouladi M, et al. Conformal radiation therapy for pediatric patients with low-grade glioma: results from the children's oncology group phase 2 study ACNS0221. Int J Radiat Oncol Biol Phys. 2019;103:861–8.
- Kanamori M, Suzuki H, Takei H, Sonoda Y, Uenohara H, Tominaga T. Malignant transformation of diffuse astrocytoma to glioblastoma associated with newly developed BRAF V600E mutation. Brain Tumor Pathol. 2015;33(1):50–6.
- Murphy ES, Leyrer CM, Parsons M, Suh JH, Chao ST, Yu JS, et al. Risk factors for malignant transformation of low-grade glioma. Int J Radiat Oncol Biol Phys. 2018;100:965–71.
- Broniscer A. Malignant transformation of low-grade gliomas in children: lessons learned from rare. J Clin Oncol. 2015;33:978–9.
- 20. Broniscer A, Baker SJ, West AN, Fraser MM, Proko E, Kocak M, et al. Clinical and molecular characteristics of malignant transformation of low-grade glioma in children. J Clin Oncol. 2007;25:682–9.
- Ho CY, Mobley BC, Gordish-Dressman H, VandenBussche CJ, Mason GE, Bornhorst M, et al. A clinicopathologic study of diencephalic pediatric low-grade gliomas with BRAF V600 mutation. Acta Neuropathol. 2015;130(4):575–85.
- Del BF, Ceglie G, Cacchione A, Alessi I, Colafati GS, Carai A, et al. BRAF V600E inhibitor (vemurafenib) for BRAF V600E mutated low grade gliomas. Front Oncol. 2018;8:526.
- Nicolaides T, Nazemi KJ, Crawford J, Kilburn L, Minturn J, Gajjar A, et al. Phase I study of vemurafenib in children with recurrent or progressive BRAF V600E mutant brain tumors: Pacific Pediatric Neuro-Oncology Consortium study (PNOC-002). Oncotarget. 2020;11:1942–52.

- Kaley T, Touat M, Subbiah V, Hollebecque A, Rodon J, Lockhart AC, et al. BRAF inhibition in BRAFV600-mutant gliomas: Results from the VE-BASKET study. J Clin Oncol. 2018;36:3477–84.
- Robinson GW, Orr BA, Gajjar A. Complete clinical regression of a BRAF V600E-mutant pediatric glioblastoma multiforme after BRAF inhibitor therapy. BMC Cancer. 2014;14:1–5.

Publisher's Note

Springer Nature remains neutral with regard to jurisdictional claims in published maps and institutional affiliations.

Ready to submit your research? Choose BMC and benefit from:

- fast, convenient online submission
- thorough peer review by experienced researchers in your field
- rapid publication on acceptance
- support for research data, including large and complex data types
- gold Open Access which fosters wider collaboration and increased citations
- maximum visibility for your research: over 100M website views per year

At BMC, research is always in progress.

Learn more biomedcentral.com/submissions

