CASE REPORT

Open Access

Lethal perinatal hypophosphatasia caused by a novel compound heterozygous mutation: a case report



Fengdan Yu, Junyi Wang^{*} and Xiaojing Xu

Abstract

Background: Hypophosphatasia (HPP) is a rare hereditary disorder characterized by defective bone and tooth mineralization and deficiency of tissue non-specific alkaline phosphatase (TNAP) activity. The clinical presentation of HPP is highly variable, and the prognosis for the infantile form is poor.

Case presentation: This study reports a male infant diagnosed with lethal perinatal HPP. His gene analysis showed two heterozygous missense variants c.406C > T (p.R136C) and c.461C > T (p.A154V). The two mutations originated separately from his parents, consistent with autosomal recessive perinatal HPP, and the c.461C > T (p.A154V) was the novel mutation. Three-level structure model provide an explanation of the two mutated alleles correlating with the lethal phenotype of our patient. Results of SIFT, PolyPhen_2, and REVEL showed two mutations were pathogenic.

Conclusions: We demonstrated a case of perinatal lethal HPP caused by two heterozygous mutations, and one of which was novel. This finding will prove relevant for genetic counseling and perinatal gene testing for affected families.

Keywords: Hypophosphatasia, Tissue non-specific alkaline phosphatase, Gene mutation

Background

Hypophosphatasia (HPP) is a rare hereditary disorder characterized by defective bone and tooth mineralization and deficiency of tissue non-specific alkaline phosphatase (TNAP) activity [1], which was first described in 1948 by Rathbun [2]. The clinical presentation of HPP is highly variable, ranging from death in utero to adult dental problems and osteopenia. There are six subtypes of HPP including lethal perinatal, prenatal (or perinatal) benign, infantile, childhood, adult, and odontohypophosphatasia [3]. Lethal perinatal HPP is the most severe. Lethal perinatal and infantile forms are autosomal recessive, while the other milder forms are either autosomal dominant or recessive [3]. Babies affected with lethal perinatal HPP show rapidly worsening alterations of calcium/phosphate metabolism (hypercalcemia), apnea, seizures, and progressive encephalopathy. Severe

* Correspondence: wangjunyi1210@sina.com

Department of Neonatal Intensive Care Unit, The First Hospital of Tsinghua University, No. 6, Jiuxianqiao, Chaoyang District, Beijing 100016, China



respiratory problems, due to chest deformities and lung hypoplasia, are the direct cause of death. HPP affects all races around the world, with a highly variable prevalence. The prevalence of severe form is particularly high in American, Canada, European and Japan, estimated at 1:100,000, 1:100,000, 1:300,000 and 1:900, 000, respectively [4–8]. The clinical diagnosis of HPP is based on medical history, physical examination, laboratory findings, and typical X-ray skeletal alterations [9, 10]. In addition, genetic analysis is also an important form to clarify doubtful cases [3]. Analysis of the fetal DNA of cells obtained from the amniotic fluid has been used to diagnosis lethal perinatal HPP. Enzyme replacement therapy has been used to treat perinatal HPP in clinic [11].

In this study, we present a patient who was affected with lethal perinatal HPP because of a novel combination of heterozygous ALPL mutations. Two mutations, c.406C > T (p.R136C) and c.461C > T (p.A154V), originated separately from his parents, consistent with autosomal recessive perinatal HPP, and the c.461C > T

© The Author(s). 2019 **Open Access** This article is distributed under the terms of the Creative Commons Attribution 4.0 International License (http://creativecommons.org/licenses/by/4.0/), which permits unrestricted use, distribution, and reproduction in any medium, provided you give appropriate credit to the original author(s) and the source, provide a link to the Creative Commons license, and indicate if changes were made. The Creative Commons Public Domain Dedication waiver (http://creativecommons.org/publicdomain/zero/1.0/) applies to the data made available in this article, unless otherwise stated.

(p.A154V) was the novel mutation. Three-dimensional structure model was used to predict functional impairment of the mutant TNAP protein, which provided an explanation of the two mutated alleles correlating with the lethal phenotype of our patient. The aim of our study was to improve the clinician's understanding of the disease, strengthen genetic counseling and prenatal diagnosis, and reduce the birth rate of such children.

Case presentation

A male infant was referred to our hospital due to tachypnea for 2 h after birth. He was a full-term infant of a G2P1 mother who had hypothyroidism and took euthyrox orally during pregnancy. His weight was 3560 g. Apger scores were 10 points and patient had no asphyxia after birth. Amniotic fluid was clear. Fetal heart monitoring suggested early deceleration, but there were no abnormality in umbilical cord and placenta. Prenatal B-scan ultrasonography at 25 weeks suggested that one side of the 2-4 vertebrae in fetal thoracic spine was small. However, complete fetal magnetic resonance imaging (MRI) showed no abnormality. Prenatal B-scan ultrasonography at 32 weeks suggested that the femurs were shorter than those at approximately 3 weeks gestation. The echoes on both sides of the thoracic spine were asymmetrical, and the corresponding parts of the spinal canal were thin. However, no more attention was paid to abnormal phenomena.

The infant gradually developed dyspnea 10 min after birth which was characterized by shortness of breath and cyanosis and accompanied by suction and sputum, and was then transferred to neonatal treatment. Physical examination results were as follows: his breath rate was 60 times / min, heart rate was 130 beats / min, length was 47 cm, head circumference was 34 cm, chest circumference was 31 cm. The symptoms of the patient were sobriety, poor response, convulsions, positive signs of three concaves, cyanosis of the lips. He had a short limbs, soft skull, narrow chest and soft abdomen. His bilateral lung breath sounds was rough without moist rale, heart sounds was strong and firm without pathologic murmur. His bowel sounds were normal, muscle force of the limbs was low, and the original reflection was incomplete. Blood test findings were as follows: PH 7.261, PO₂ 38mmhg, PCO₂ 55mmhg, Base excess 5 mmol/L, HCO₃ 22.6 mmol/L, Haemachrome 18.4 g/dl, suggesting type II respiratory failure.

Non-invasive ventilator was given immediately after admission, the dyspnea was relieved, and blood gas returned to normal. However, the children suffered from recurrent dyspnea after withdrawal, which was aggravated after activities or crying. Oxygen delivery could not be stopped and needs to be used repeatedly because of the dynamic increase of partial pressure of CO_2 in patients. On the 6th day after admission, epilepsies occurred, characterized by involuntary sucking movements, or systemic ankylosis, and the effect of anti-convulsant drugs was poor. Repeated dyspnea was a breakthrough point, the patient underwent chest X-ray, skull CT, long bone X-ray and laboratory examination. The chest and abdomen X-ray demonstrated thickened lung texture, visible ground-glass shadow, bell-shaped thoracic cage, thin ribs, and the absence of multiple attachments of the thoracolumbar spine (Fig. 1a). The X-ray of limb long bone demonstrated the bone characteristics on bilateral humerus, ulnar and radial bones, tibiofibula proximal and distal was irregular with multiple low-density lines. Bone fragments were seen on the distal femur (Fig. 1b). Head computed tomography (CT) demonstrated significantly reduced bone density and multiple skull osteogenesis imperfecta (Fig. 1c). Ophthalmologic consultation showed sclera was light blue. Serum biochemical test revealed that ALP was less than 5 IU/L in both measurements (normal range 45-125 IU/L). The level of blood calcium and phosphorus were normal. Based on the clinical and biochemical findings, the male infant was diagnosed as having HPP. Tracing the family history, his parents were asymptomatic, married and nonconsanguineous. To identify the underlying genetic defect, we performed molecular genetic testing for the ALPL gene. Parents were informed of the purpose of the study and signed the informed consent. The Ethics Committee of The First Hospital of Tsinghua University approved this study.

Genomic DNA was isolated from peripheral blood leukocytes using the DNA purifcation kit (Omega Bio-tek, Inc., Norcross, USA) according to the manufacturer's instructions. All coding exons and their flanking intronic sequences of the ALPL gene were amplified by polymerase chain reaction (PCR) using primers (Shanghai biological engineering co. LTD, Shanghai, China) on a thermal cycler (Biosystems, Foster City, CA, USA). Direct sequencing was performed using the same primer sets and ABIBigDye3.1 (Biosystems, Rotkreuz, Switzerland) on the kit ABI313OXI genetic analyzer (Biosystems, Foster City, CA, USA). To identify any sequence variants, the sequences were compared with reference sequences for the ALPL gene (GRCh37/hg19) using chromas sequencher software (Technelysium, Australia). Two heterozygous missense variants were found in both alleles of this patient; they were separately from his parents. The father's mutation was c.406C > T (p.R136C) and mother's mutation was c.461C > T(p.A154V). The father and mother of the infant were confirmed to be heterozygous carriers of each variant

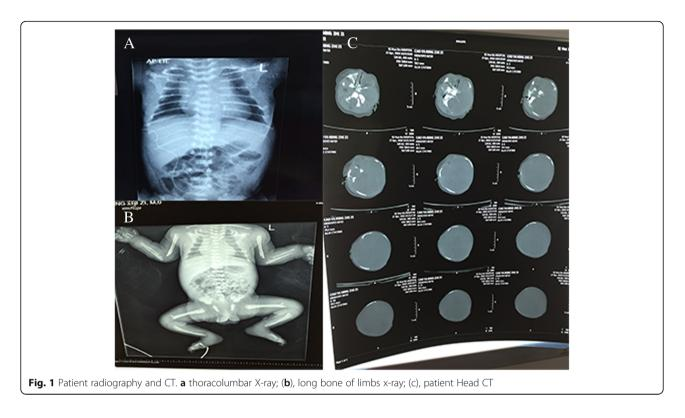

(Fig. 2). Genetic testing confirmed the diagnosis of HPP.

Discussion and conclusions

The infant presented typical severe clinical manifestations, such as dyspnea, short limbs, respiratory failure, abnormal serum ALP, which were similar to previous report [3]. The patient gave up treatment for 19 days in hospital and died on the second day after discharge. His epilepsies did not improve after treatment with a variety of antiepileptic drugs. Epilepsy in infant HPP is usually associated with a deficiency of vitamin B6 in the central nervous system [12]. Pyridoxal 5'-phosphate, the active form of vitamin B6, involve

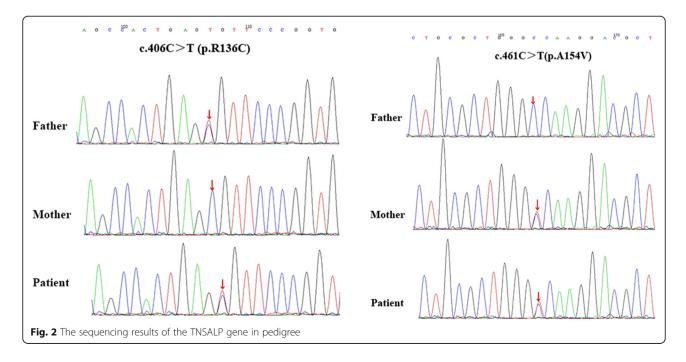

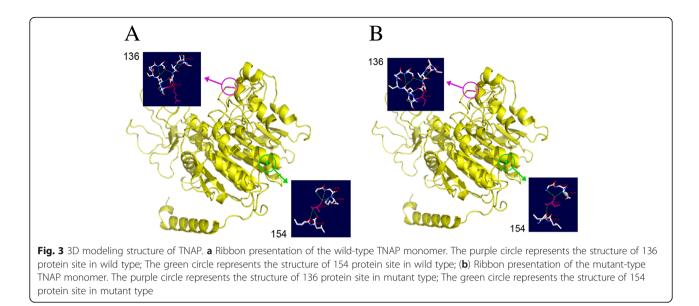

in the synthesis of various neurotransmitters in the brain. Pyridoxal 5'-phosphate can be dephosphorylated by TNSALP. The defective metabolism in pyridoxal 5'-phosphate can lead to epilepsies [13]. Two mutations in the TNAP gene that resulted in the phenotype of lethal perinatal HPP were identified in this case. To our knowledge, the missense variant c.406C > T (p.R136C) has previously been reported [14], while the missense variant c.461C > T (p.A154V) was novel.

To investigate the correlation of phenotype and genotype, we analyzed protein functions using 3D structural analysis. It is necessary to analyze the association between genotypes and phenotypes to determine the role of each mutation in patient with compound heterozygosity of TNAP gene. Studies had shown that the mutation in gene can lead to various degrees of functional impairment and ultimately lead to the manifestation of various diseases [15-17]. The Swiss-model software (https://swissmodel. online expasy.org/interactive) was used to construct the three-level structure model of wild-type and mutant TNAP protein. In the 3D structure, the mutation of c.406C > T led to the change of amino acids 136 from arginine to cysteine compared with the wild protein structure. The side chains of the amino acids were also changed after the mutation. However, the hydrogen bonds in the vicinity did not change. The mutation of c.461C > T led to the change of amino acids 154 from alanine to valine. The hydrogen bonds between 154 amino acid and 151 leu disappeared, and the hydrogen bonds between 154amino acid and 158 gly disappeared. The side chains of amino acids were also changed after the mutation (Fig. 3). In addition, three protein function prediction software SIFT, PolyPhen_2 and REVEL have shown that two missense variant in this study were pathogenic.

Up to now, there have been 388 genetic variations of the ALPL gene responsible for HPP (for a review, see ALPL gene mutations database on line: http://www. sesep.uvsq.fr/03_hypo_mutations.php). The clinical manifestations of HPP are highly variable, ranging from death in utero to adult dental problems and osteopenia. At present, enzyme replacement therapy has been used in clinic [11], and gene therapy is still under study. Genetic testing is used to diagnose hypophosphatemia. However, the results showed that the structure of these two mutants changed significantly and the damage of phosphatase function could be predicted well. These findings are related to the clinical presentation of the infant.

In conclusion, this study reported a rare case of perinatal HPP, which is caused by two heterozygous deleterious mutations (c.406C > T (p.R136C) and c.461C > T (p.A154V)) in the TNAP gene. Among them c.461C > T was a novel mutation. The results of 3D structural modeling showed that both mutations can led to significant structural alteration and the loss of phosphatase activity. Our study will promote the clinician's understanding of the disease and strengthen the genetic counseling and prenatal diagnosis.

Abbreviation

ALP: Alkaline phosphatase; CT: Computed tomography; HPP: Hypophosphatasia; MRI: Magnetic resonance imaging; TNAP: Tissue non-specific alkaline phosphatase

Acknowledgments

None

Funding

Not applicable.

Availability of data and materials

All data generated or analyzed during this study are included in this published article.

Authors' contributions

XX conceived and designed this study. FY conducted, analyzed and checked the data, and provided materials and samples. JW provided administrative support. All authors read and approved the final manuscript.

Ethics approval and consent to participate

Not applicable.

Consent for publication

Written informed consent was obtained from the parents for publication of this Case Report and any accompanying images. A copy of the written consent is available for review by the Editor of this journal.

Competing interests

The authors declare that they have no competing interests with respect to the research, authorship, and/or publication of this article.

Publisher's Note

Springer Nature remains neutral with regard to jurisdictional claims in published maps and institutional affiliations.

Received: 12 December 2018 Accepted: 31 March 2019 Published online: 13 April 2019

References

- Linglart A, Biosse-Duplan M. Hypophosphatasia. Curr Osteoporos Rep. 2016; 14(3):95–105. https://doi.org/10.1007/s11914-016-0309-0.
- Rathbun JC. Hypophosphatasia; a new developmental anomaly. Am J Dis Child. 1948;75(6):822–31.
- Bianchi ML. Hypophosphatasia: an overview of the disease and its treatment. Osteoporos Int. 2015;26(12):2743–57. https://doi.org/10.1007/ s00198-015-3272-1.
- Orton NC, Innes AM, Chudley AE, Bech-Hansen NT. Unique disease heritage of the Dutch-German Mennonite population. Am J Med Genet A. 2008; 146A(8):1072–87. https://doi.org/10.1002/ajmg.a.32061.
- 5. Fraser D. Hypophosphatasia. Am J Med. 1957;22(5):730-46.
- Mornet E, Yvard A, Taillandier A, Fauvert D, Simon-Bouy B. A molecularbased estimation of the prevalence of hypophosphatasia in the European population. Ann Hum Genet. 2011;75(3):439–45. https://doi.org/10.1111/j. 1469-1809.2011.00642.x.
- Watanabe A, Karasugi T, Sawai H, Naing BT, Ikegawa S, Orimo H, et al. Prevalence of c.1559delT in ALPL, a common mutation resulting in the perinatal (lethal) form of hypophosphatasia in Japanese and effects of the mutation on heterozygous carriers. J Hum Genet. 2011;56(2):166–8. https:// doi.org/10.1038/jhg.2010.161.
- Rockman-Greenberg C. Hypophosphatasia. Pediatr Endocrinol Rev. 2013; 10(Suppl 2):380–8.
- Cole DE. Hypophosphatasia update: recent advances in diagnosis and treatment. Clin Genet. 2008;73(3):232–5. https://doi.org/10.1111/j.1399-0004. 2007.00958.x.
- Mornet E. Hypophosphatasia. Orphanet J Rare Dis. 2007;2:40. https://doi.org/ 10.1186/1750-1172-2-40.
- Whyte MP. Chapter 22–Hypophosphatasia. In: Genetics of bone biology\s&\sskeletal disease; 2013. p. 337–60.
- Whyte MP. Hypophosphatasia aetiology, nosology, pathogenesis, diagnosis and treatment. Nat Rev Endocrinol. 2016;12(4):233–46. https://doi.org/10. 1038/nrendo.2016.14.
- Waymire KG, Mahuren JD, Jaje JM, Guilarte TR, Coburn SP, MacGregor GR. Mice lacking tissue non-specific alkaline phosphatase die from seizures due to defective metabolism of vitamin B-6. Nat Genet. 1995;11(1):45–51. https:// doi.org/10.1038/ng0995-45.
- 14. Crine P, Elefteriou F. Compositions comprising alkaline phosphatase and/or natriuretic peptide and methods of use thereof. US patent. 2013;13(899):359.
- Mornet E, Stura E, Lia-Baldini AS, Stigbrand T, Menez A, Le Du MH. Structural evidence for a functional role of human tissue nonspecific alkaline phosphatase in bone mineralization. J Biol Chem. 2001;276(33):31171–8. https://doi.org/10.1074/jbc.M102788200.

Page 5 of 5

- Kozlenkov A, Manes T, Hoylaerts MF, Millan JL. Function assignment to conserved residues in mammalian alkaline phosphatases. J Biol Chem. 2002; 277(25):22992–9. https://doi.org/10.1074/jbc.M202298200.
- Stec B, Holtz KM, Kantrowitz EP. A revised mechanism for the alkaline phosphatase reaction involving three metal ions. J Mol Biol. 2000;299(5): 1303–11. https://doi.org/10.1006/jmbi.2000.3799.

Ready to submit your research? Choose BMC and benefit from:

- fast, convenient online submission
- · thorough peer review by experienced researchers in your field
- rapid publication on acceptance
- support for research data, including large and complex data types
- gold Open Access which fosters wider collaboration and increased citations
- maximum visibility for your research: over 100M website views per year

At BMC, research is always in progress.

Learn more biomedcentral.com/submissions

